

DM Lab student activities

1st student activity



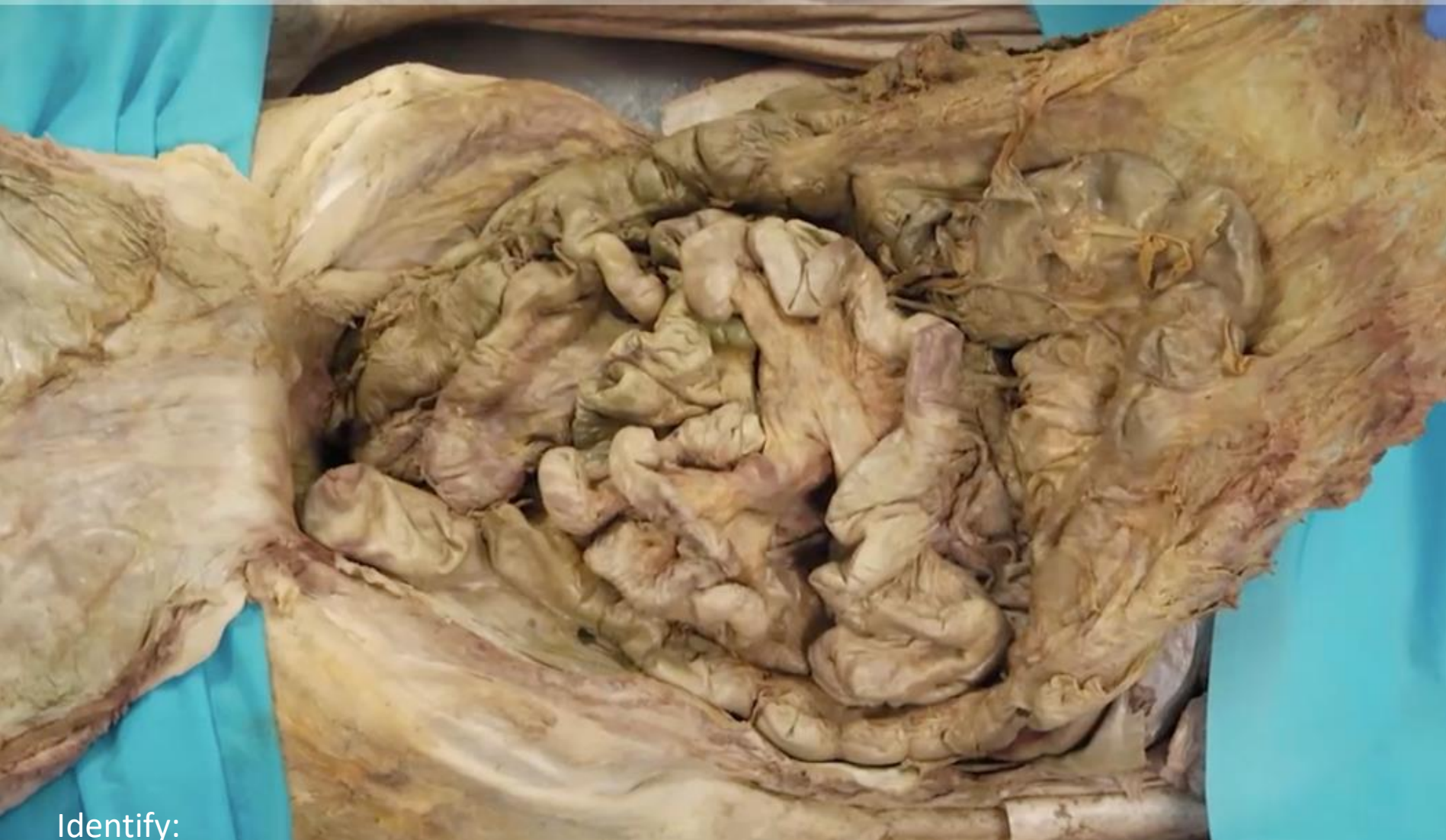

Identify:

1. Ascending colon
2. Transverse colon
3. Descending colon
4. Sigmoid colon
5. Left paracolic gutter

2nd student activity

Identify:

1. liver
2. Gall bladder
3. Spleen
4. pancreas
5. Body of stomach
6. Pylorus
7. Lesser curvature of stomach
8. Greater curvature of stomach and greater omentum





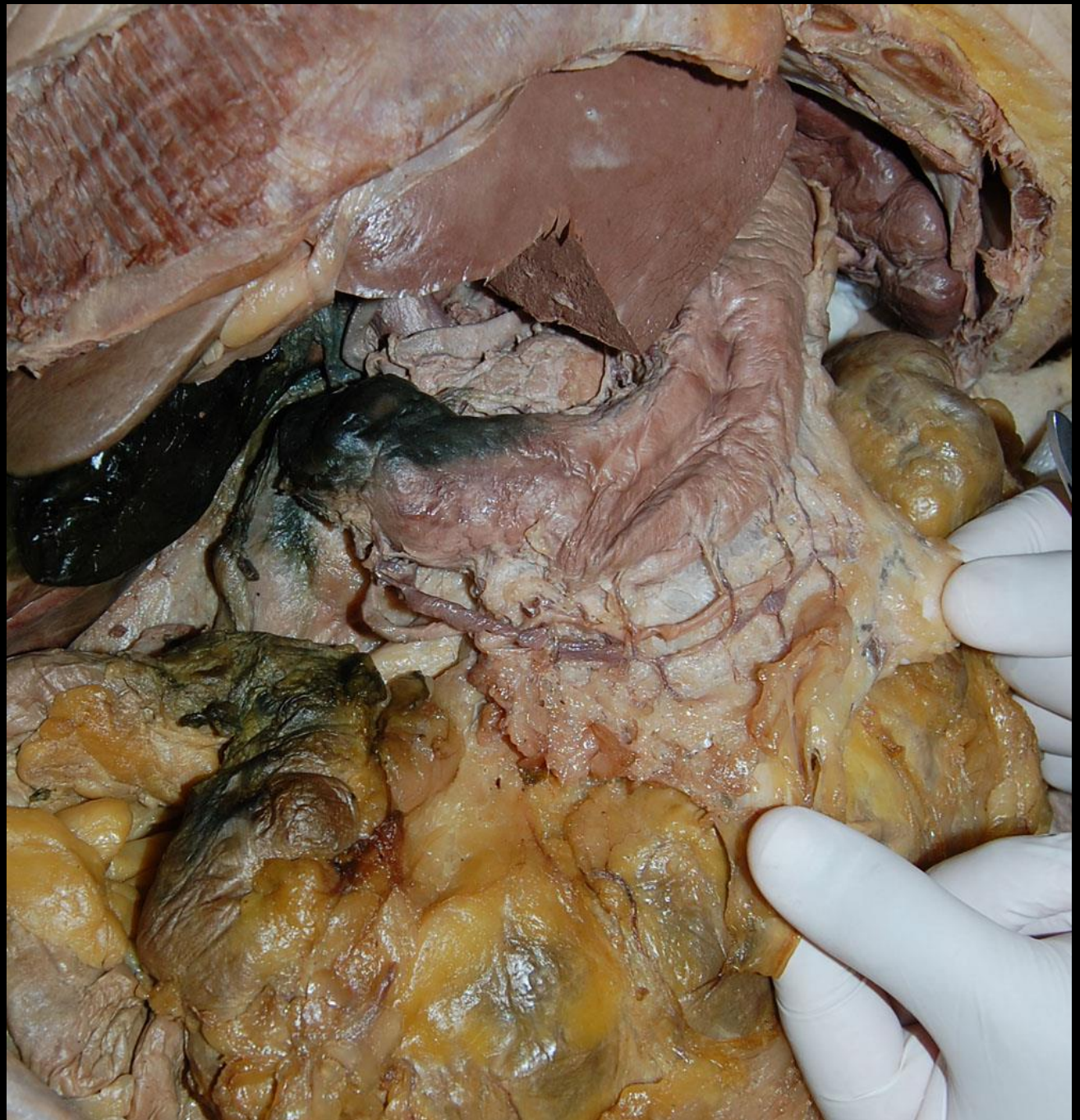

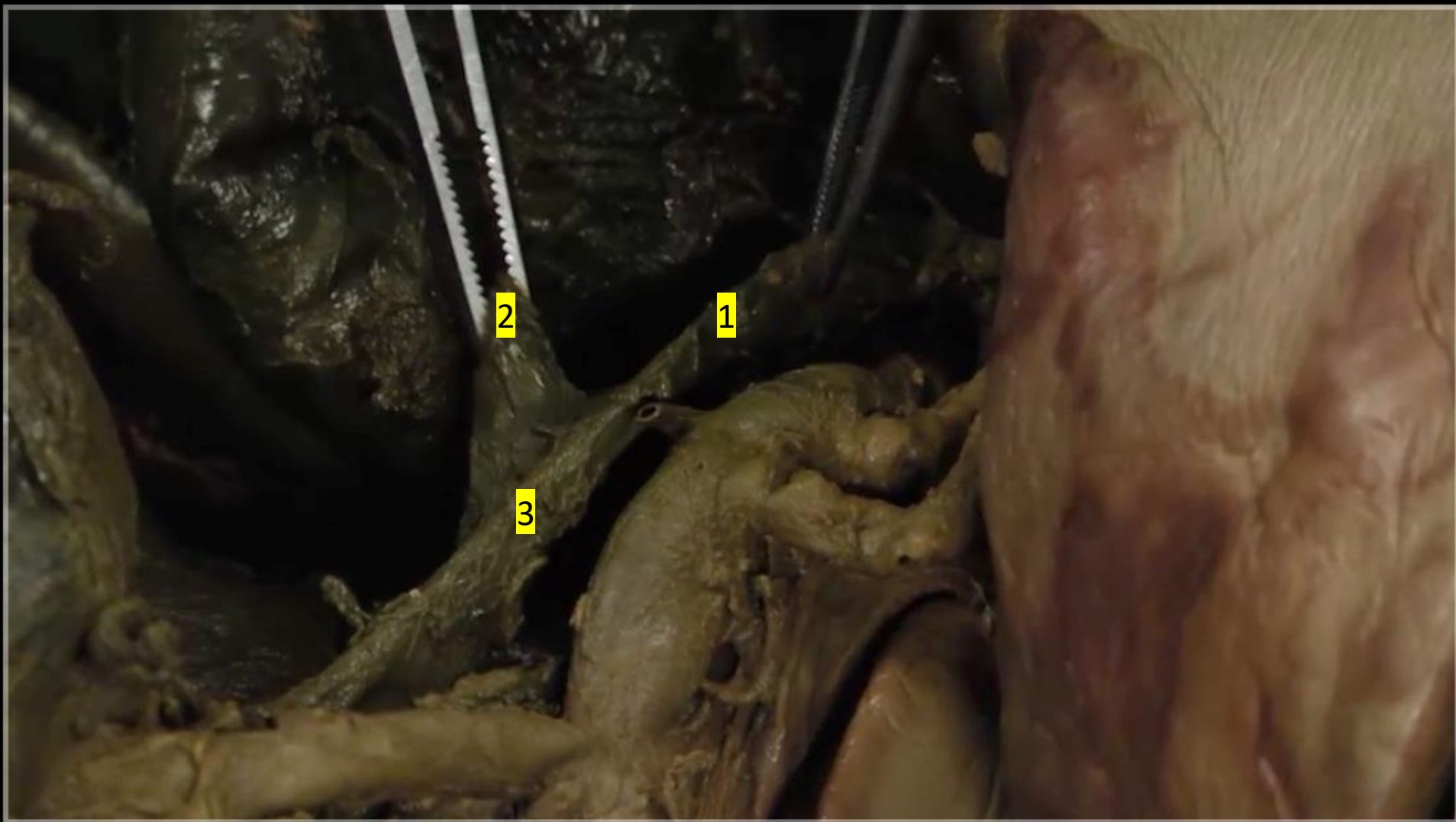

Identify 1-3

3rd student activity



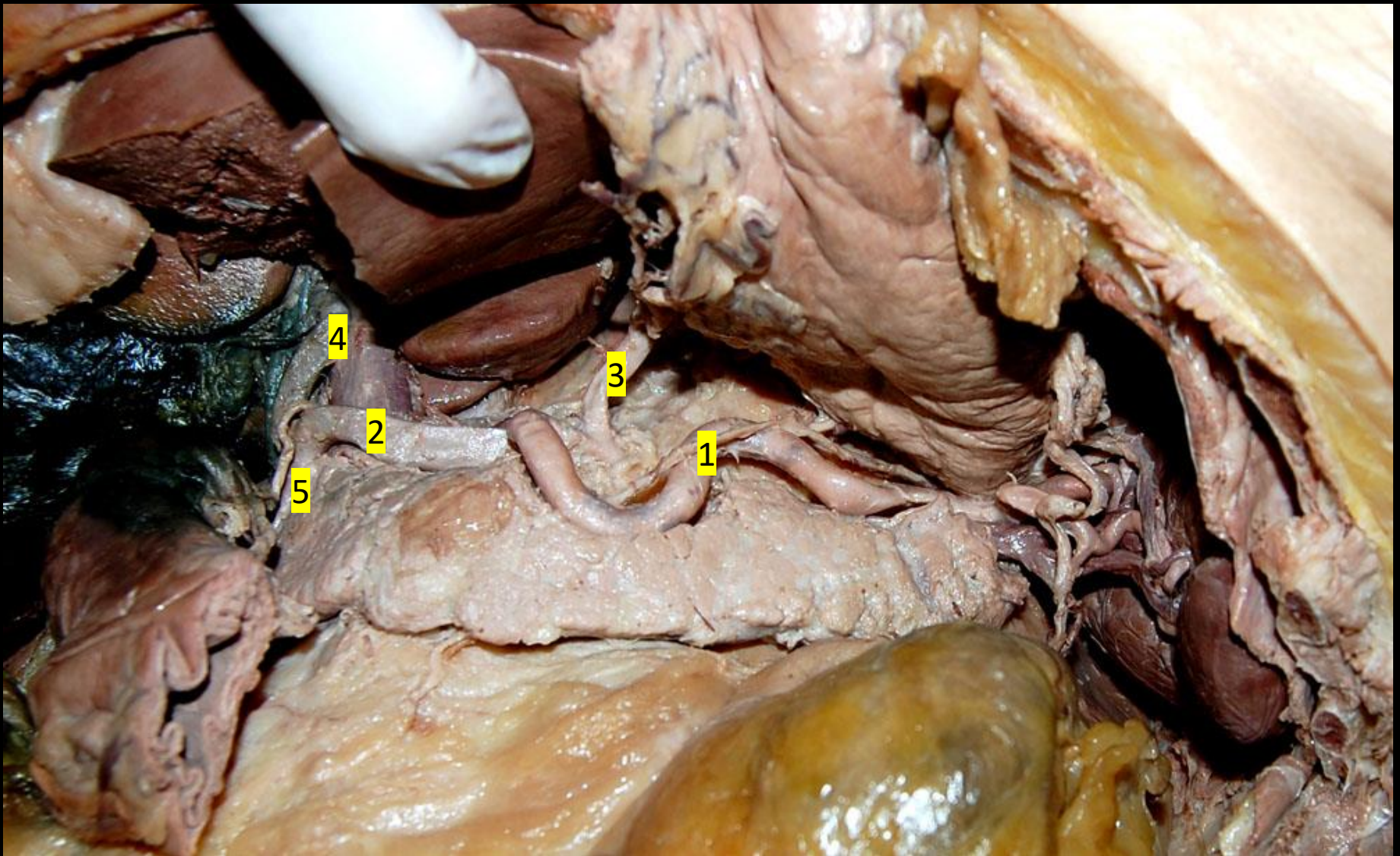

Identify the arteries labelled 1-5:

Identify the vessels
enclosed in the yellow
circle



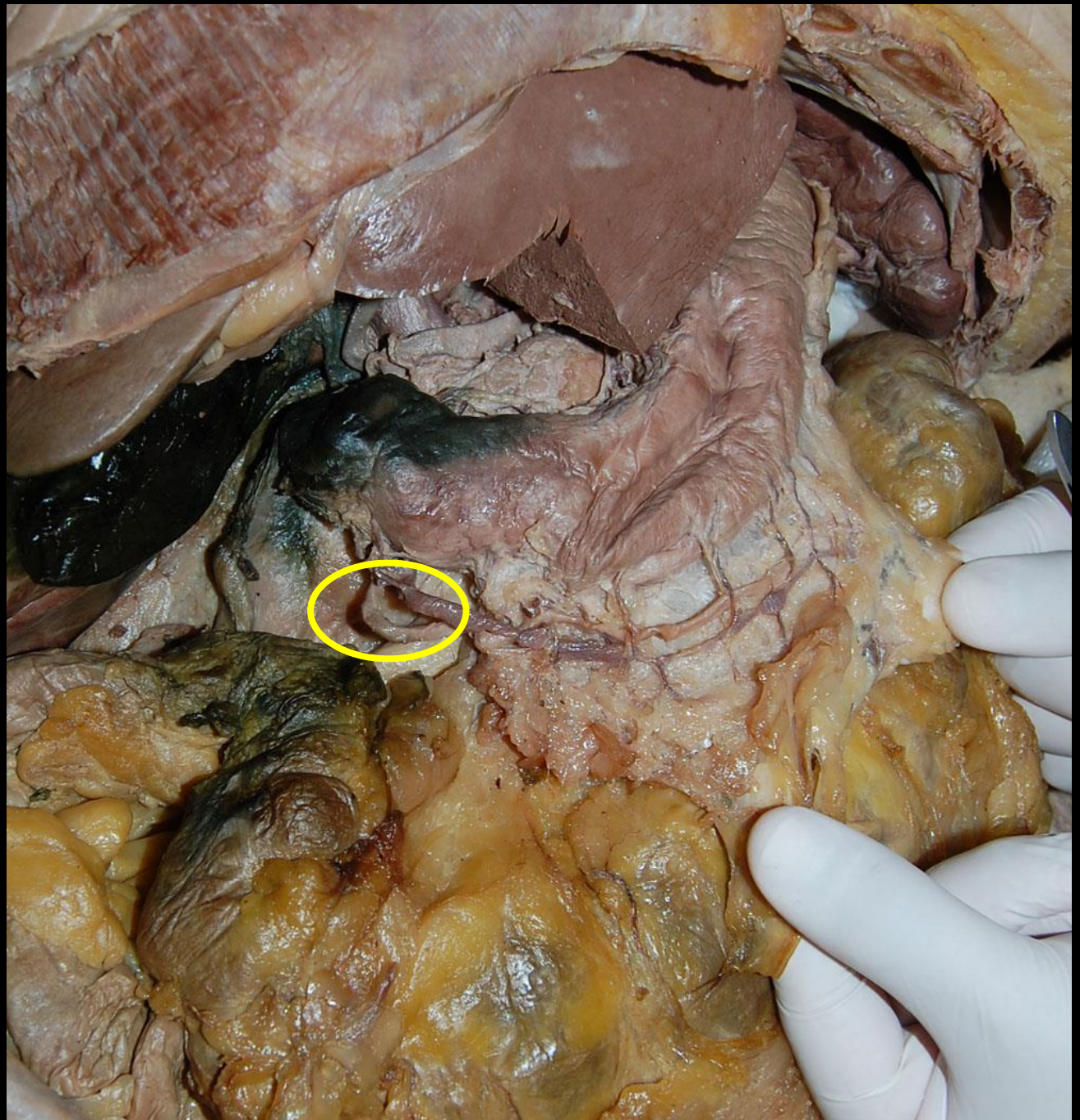

4th student activity

- Identify the GI structures labelled 1-2
- Identify the arteries labelled 3-7





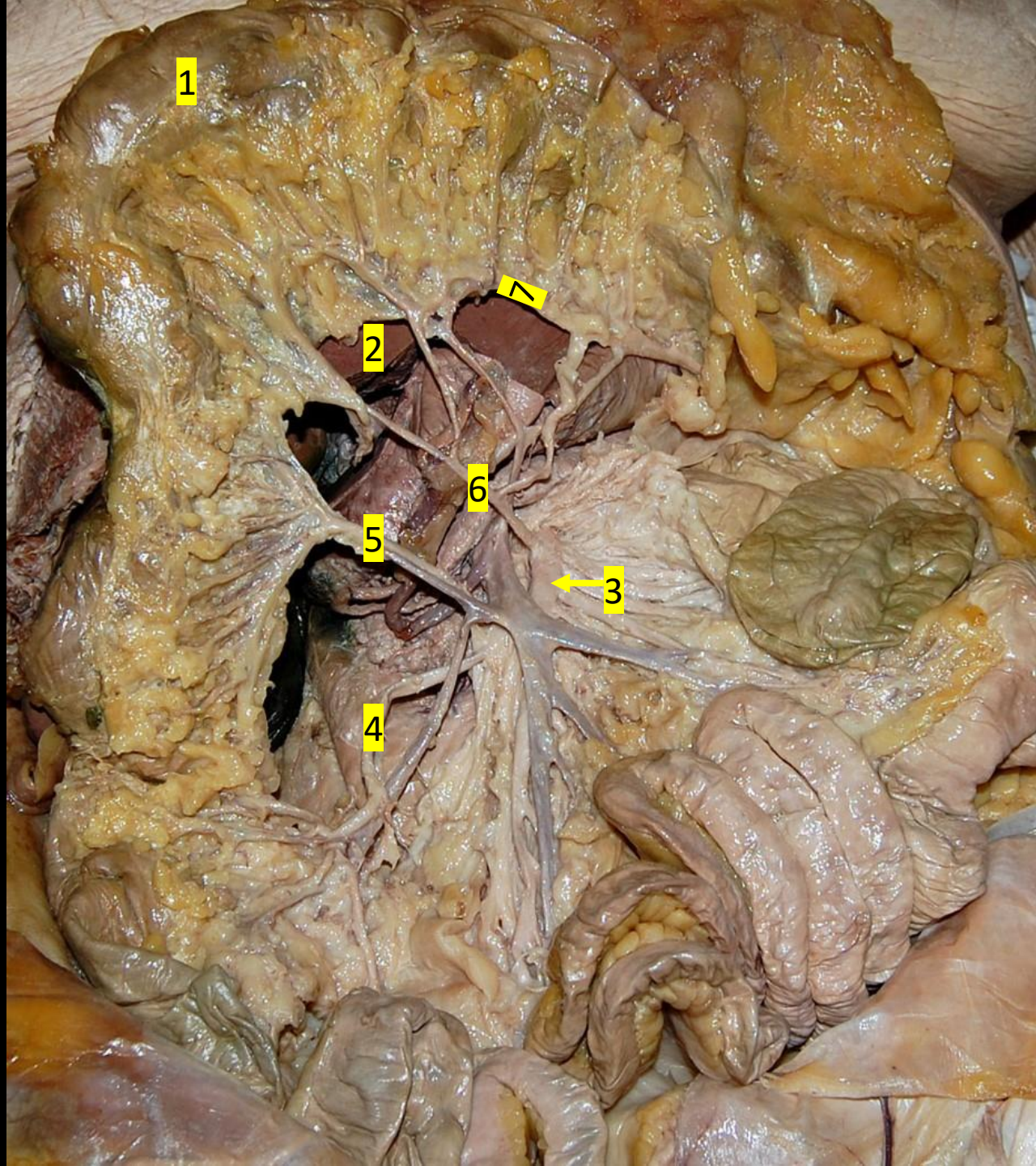

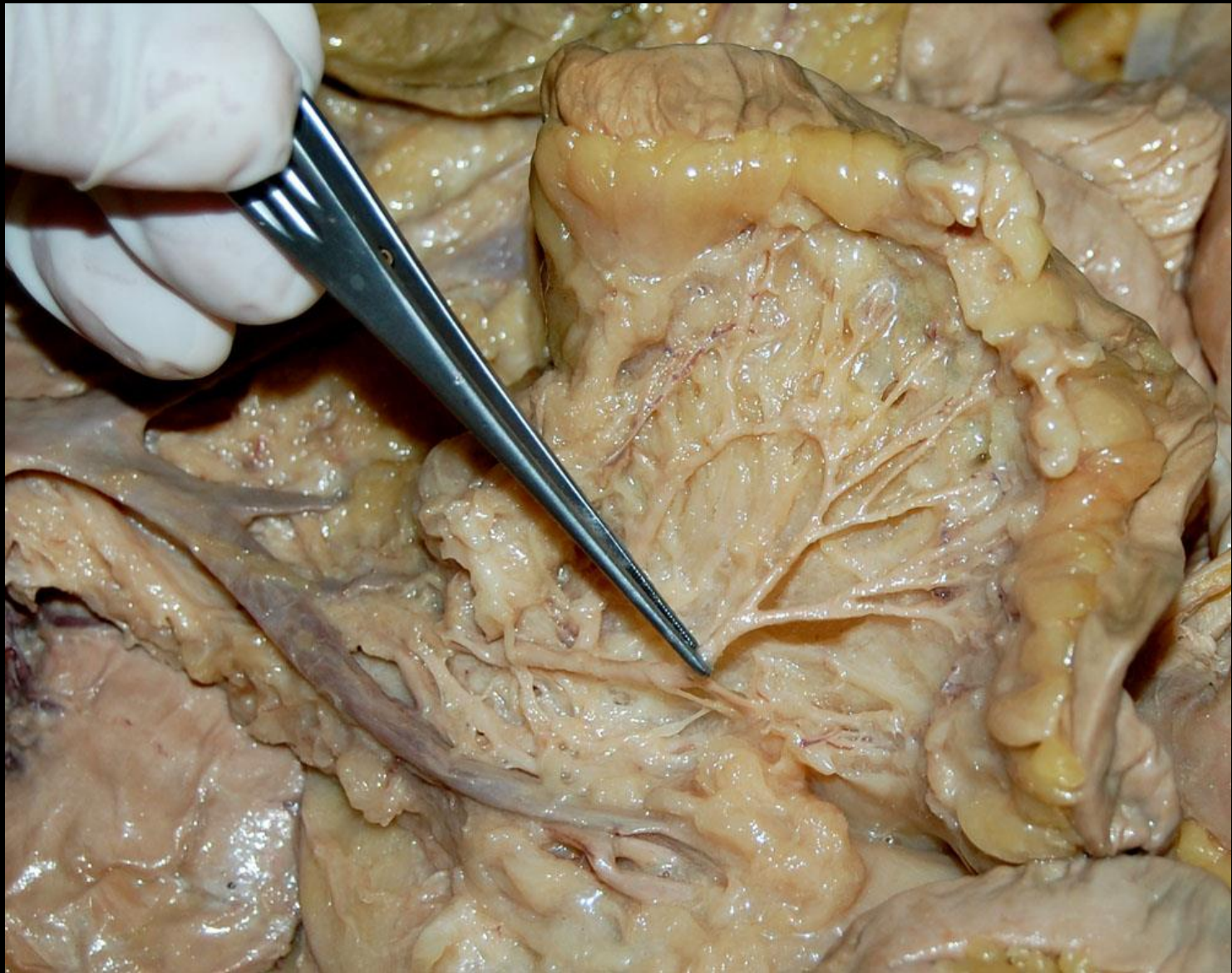

Identify the arterial arcades and vasa recta of the small bowel in the above image

5th student activity



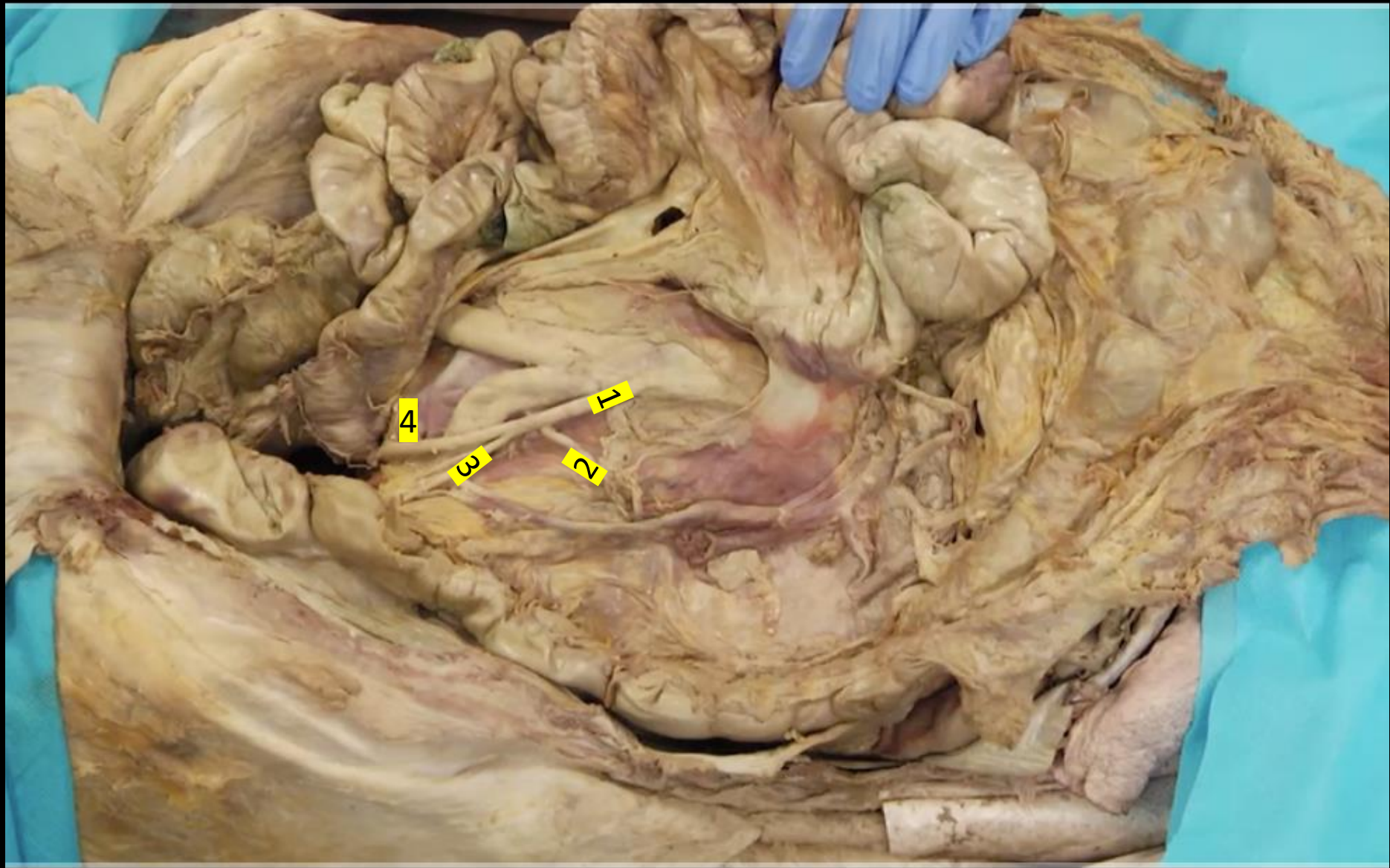

Identify 1-4

6th student activity

Identify 1-8





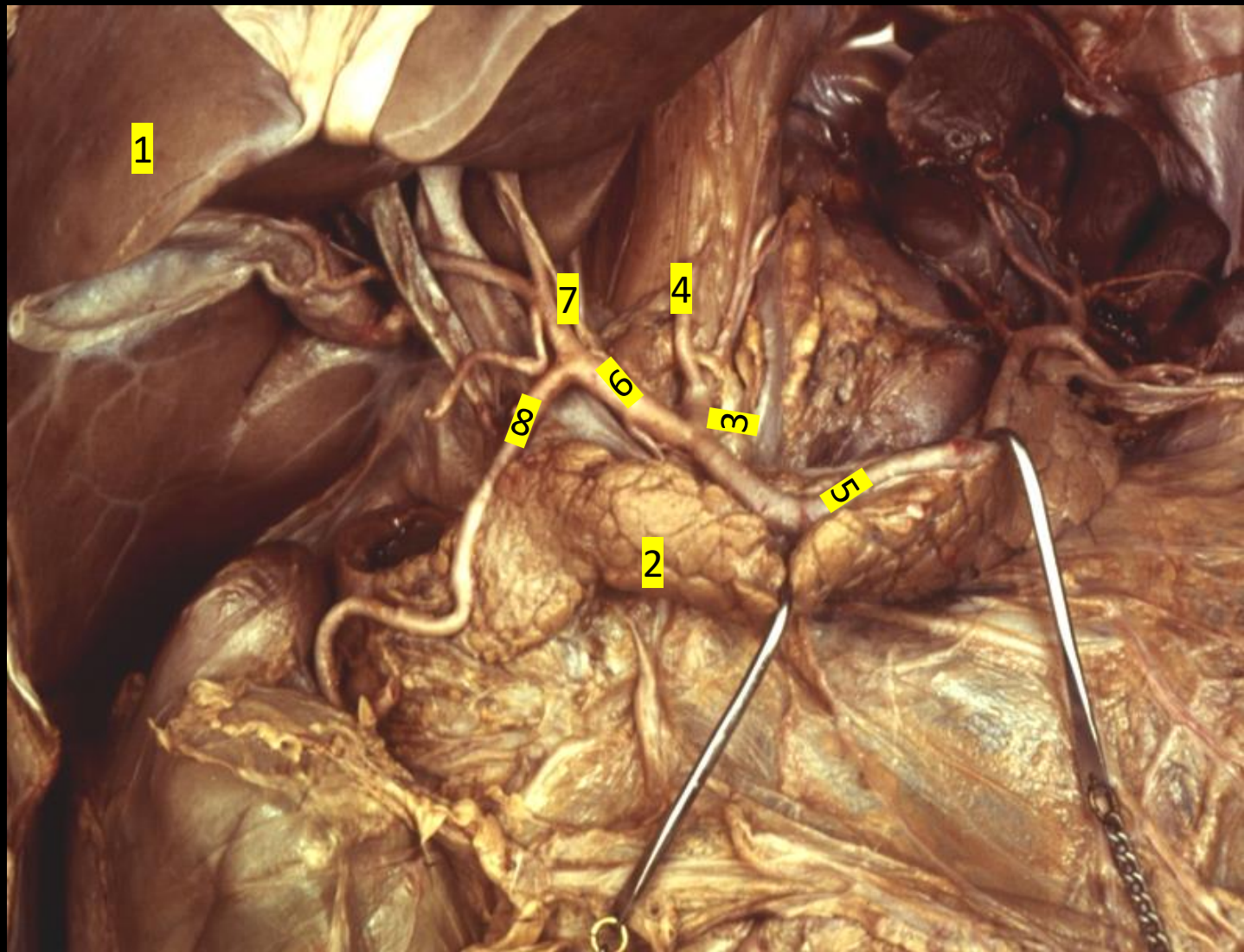

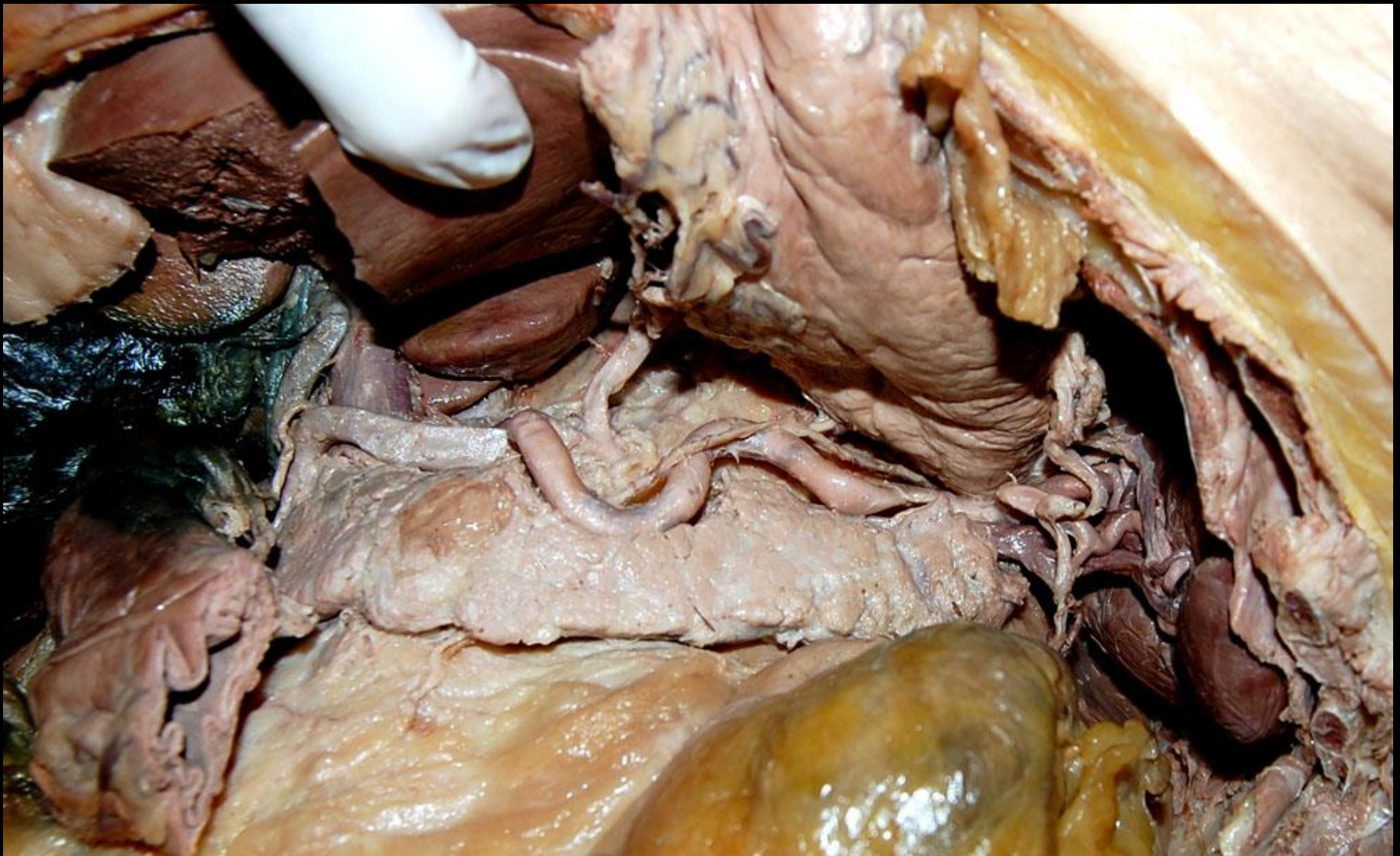

Identify:

1. Common hepatic artery
2. Proper hepatic artery
3. Common bile duct
4. Portal vein